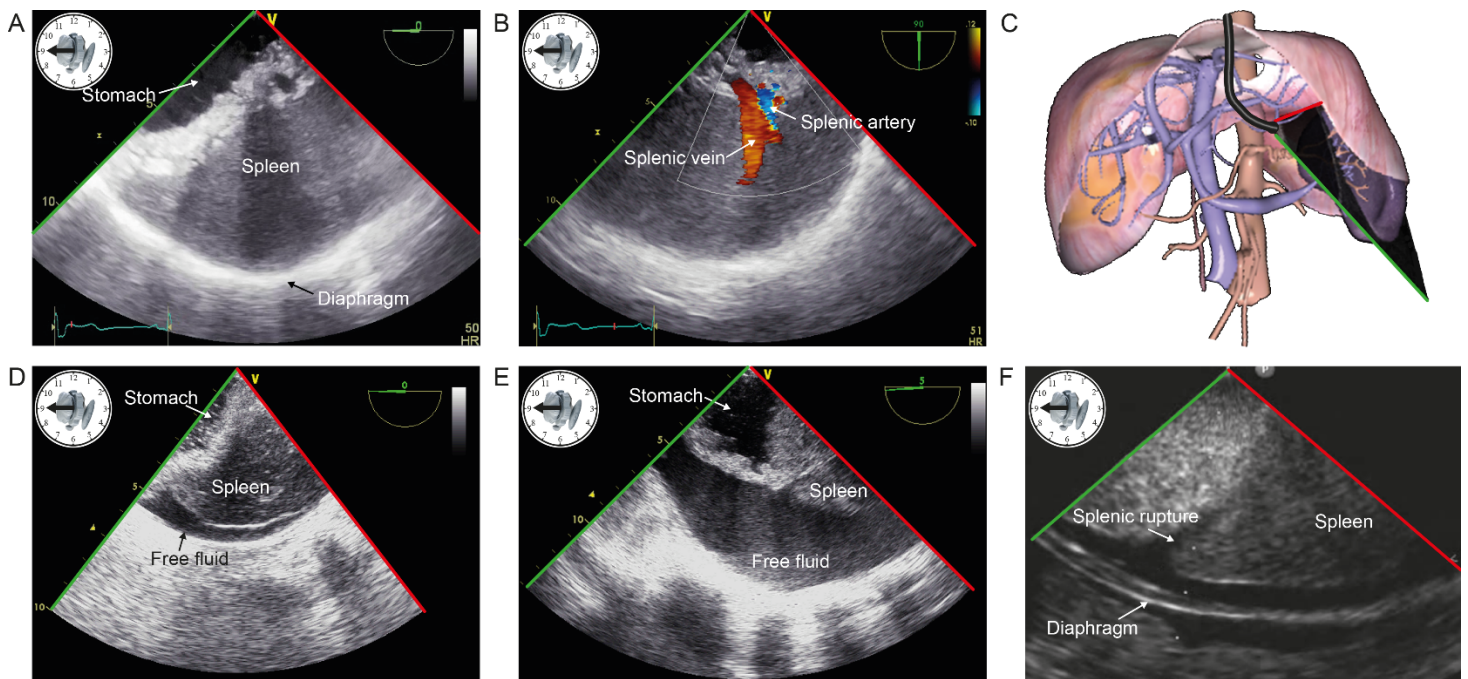




Supplemental Figure 13. Transgastric abdominal ultrasonography view #7. (A-C) Transgastric abdominal ultrasonographic view of the spleen with color Doppler. (D) Mild and (E) severe amount of peritoneal fluid in unstable patients. (F) Splenic rupture in a 26-year-old man after a car accident. (Figure 13E with permission of Poularas et al.⁸¹) (Supplemental Digital Contents 39-43, Fig 13, 13A, 13B, 13D & 13E, View 7, <http://links.lww.com/AA/D506>, <http://links.lww.com/AA/D507>, <http://links.lww.com/AA/D508>, <http://links.lww.com/AA/D509> and <http://links.lww.com/AA/D510>)