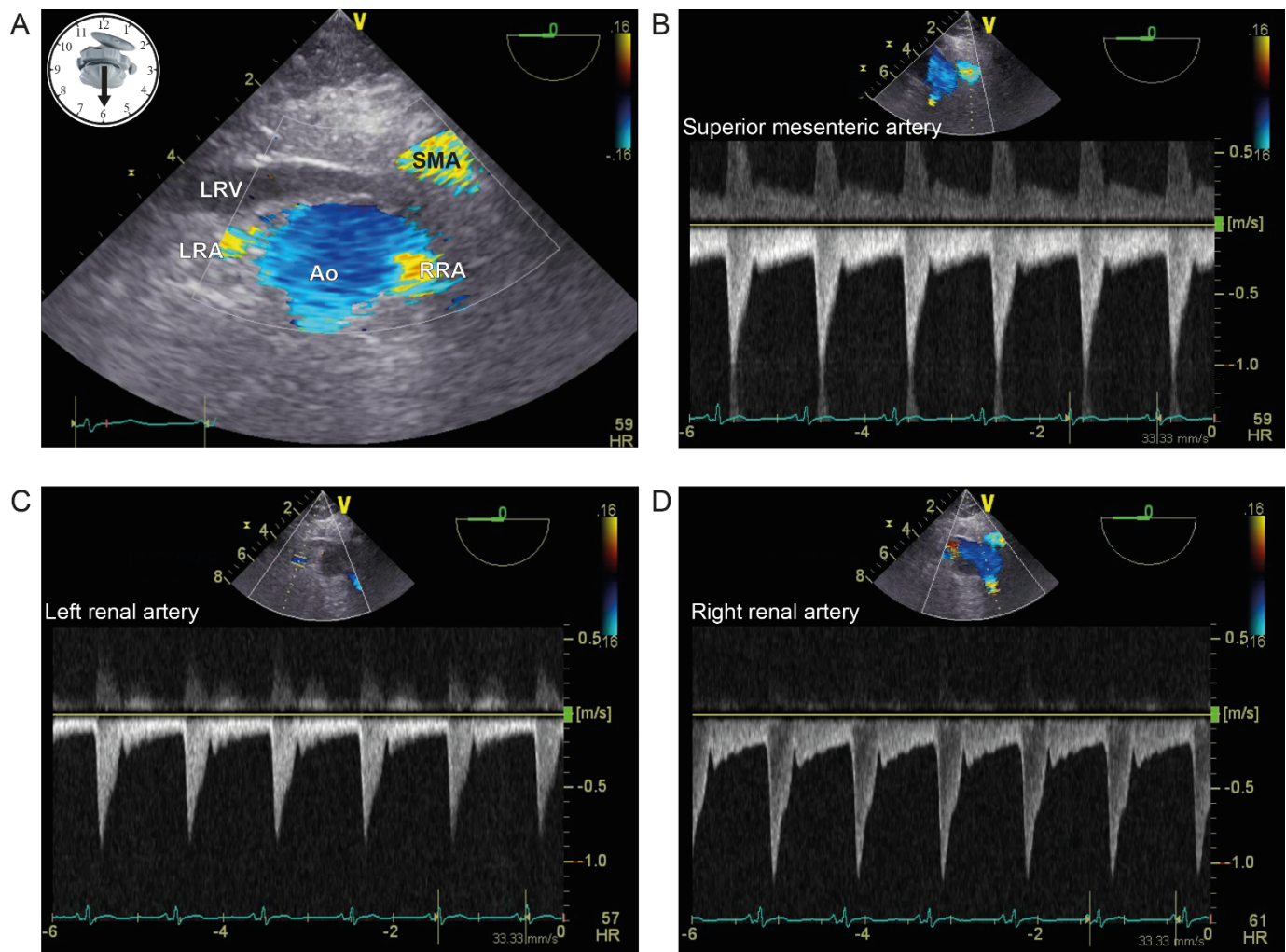




Supplemental Figure 3. Transgastric abdominal ultrasonography view #2. (A) Transgastric abdominal ultrasonography view of the aorta (Ao) and related vessels. Corresponding Doppler signals of (B) the superior mesenteric artery (SMA), (C) left renal artery (LRA), and (D) right renal artery (RRA). Abbreviation: LRV, left renal vein. (Supplemental Digital Content 8, Fig 3A, View 2, <http://links.lww.com/AA/D475>)