

Appendix 1. View of typical bladder adhesions to the lower uterine segment after cesarean delivery. Image courtesy of Gity Razavi.



Nezhat C, Grace LA, Razavi GM, Mihailide C, Bamford H. Reverse vesicouterine fold dissection for laparoscopic hysterectomy after prior cesarean deliveries. *Obstet Gynecol* 2016; 128.

The authors provided this information as a supplement to their article.

Appendix 2. Depiction of the dissection of the parametrium lateral to the uterus and cervix. Image courtesy of Gity Razavi.



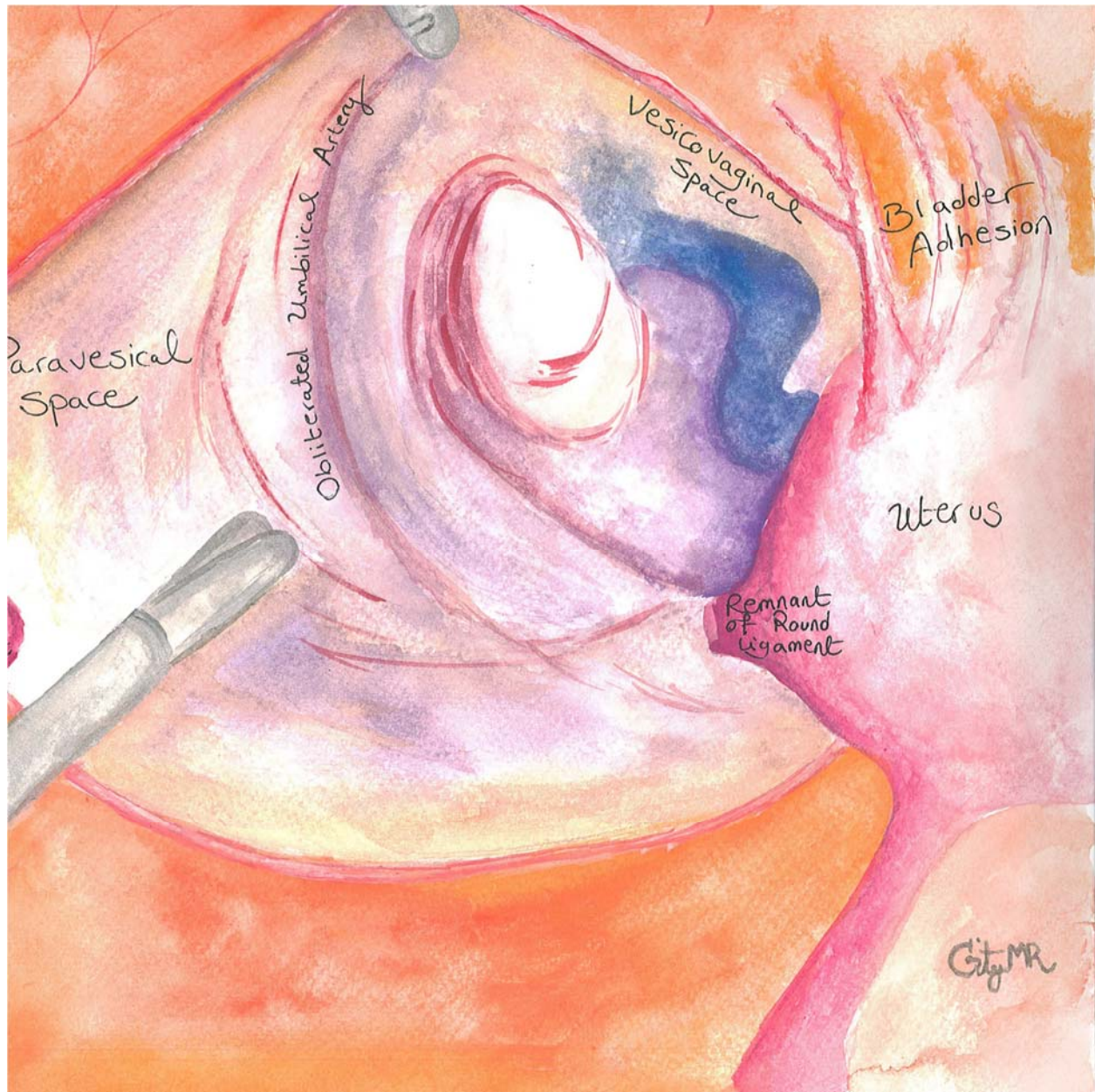

Nezhat C, Grace LA, Razavi GM, Mihailide C, Bamford H. Reverse vesicouterine fold dissection for laparoscopic hysterectomy after prior cesarean deliveries. *Obstet Gynecol* 2016; 128.

The authors provided this information as a supplement to their article.