Percutaneous Screw Stabilization of Non-Periacetabular Cancerous Pelvic Lesions

Surgical strategies to manage cancerous lesions in the non-periacetabular (NPA) areas of the pelvis are the least explored



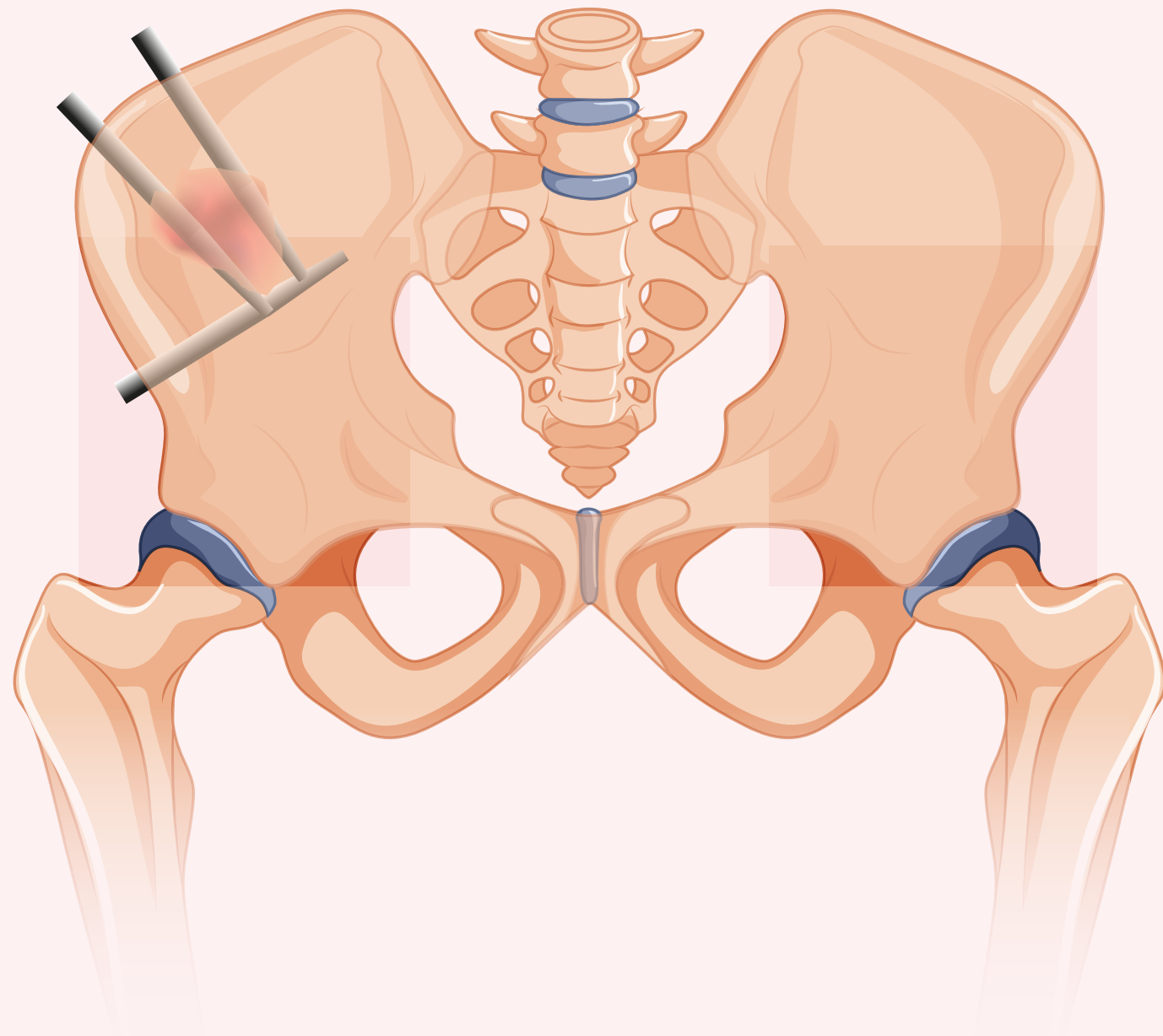

Percutaneous screw stabilization of metastatic tumors is a possible strategy to manage NPA pelvic lesions



Patients with painful NPA pelvic metastatic cancer (22)



Percutaneous screw application

Average follow-up
7 months

Study outcomes

- ✓ Pain scores
- ✓ Functionality scores

There was significant improvement in study outcomes



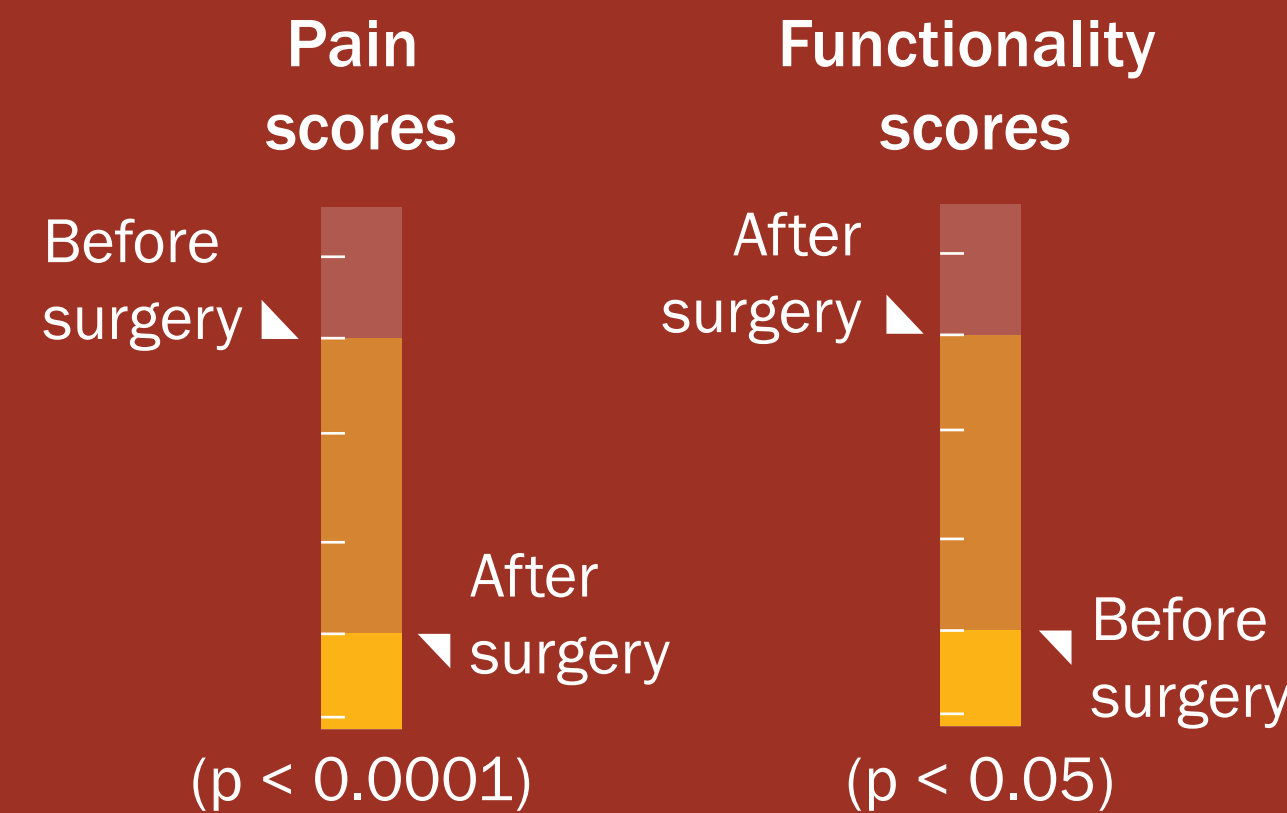

Post-operative status

- No surgical complications
- No implant failure
- No blood transfusion
- No revision surgery

In patients



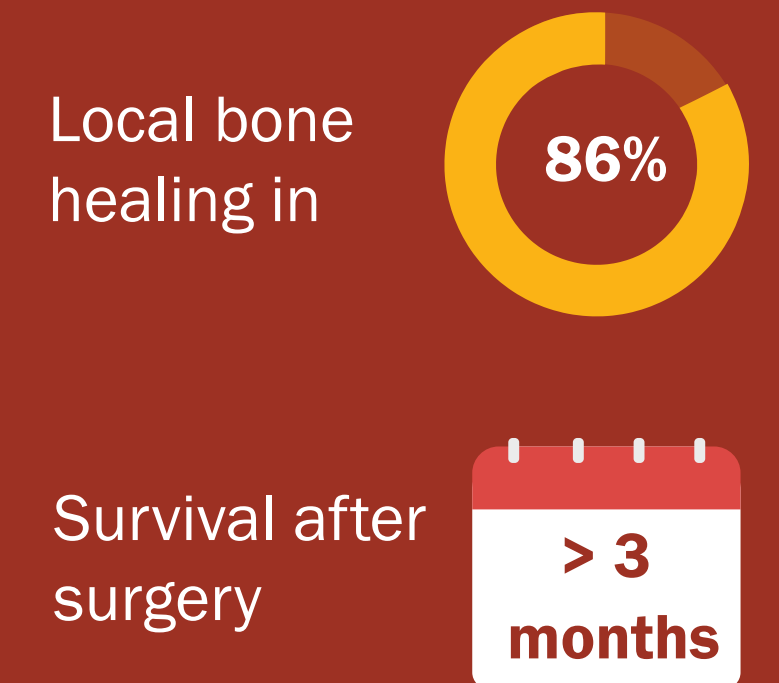

Percutaneous screw application is a safe and effective strategy for the management of metastatic non-periacetabular pelvic lesions

Percutaneous Screw Stabilization of Non-Periacetabular Pelvic Lesions Caused by Metastatic Cancer and Multiple Myeloma

Yang et al. (2022) | DOI: 10.2106/JBJS.21.00518

www.jbjs.org

theJBJS

@JBJS

