eFigure 3: White matter lesions compatible with ADEM of antibody-negative AE (FLAIR images)



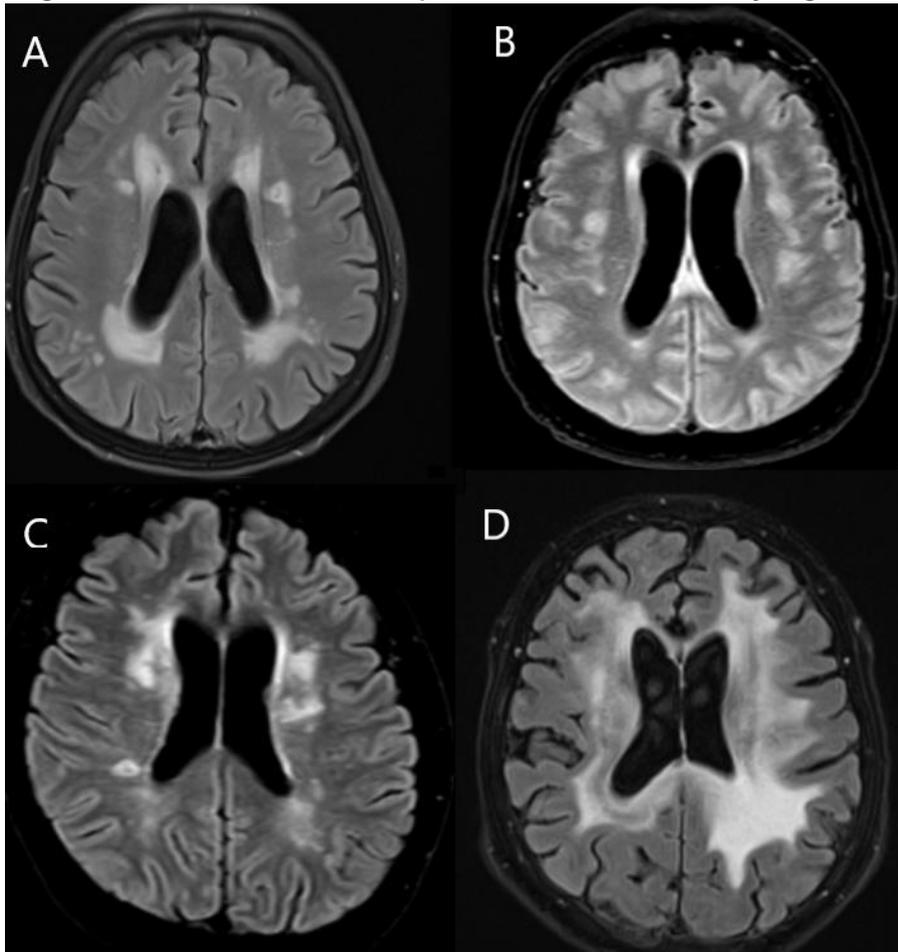

A: Patient #1, B: Patient #2, C: Patient #6, D: Patient #5