Submandibular Salivary Gland Partial Resection Surgical Tactic

Andre Auersvald
Luiz Augusto Auersvald
Curitiba, Parana
Brazil

Fixation of platysma to the skin flap



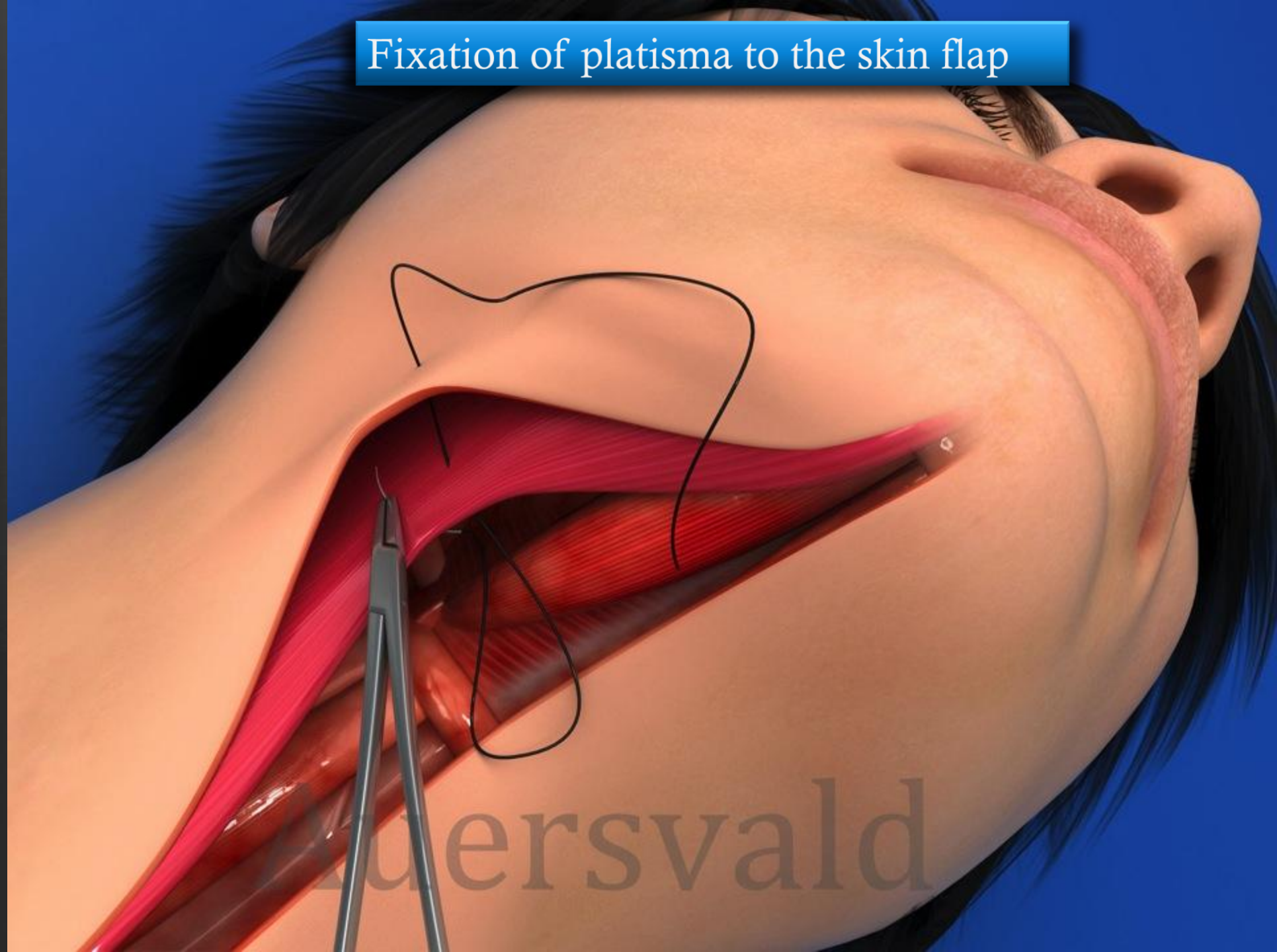

Fixation of platysma to the skin flap

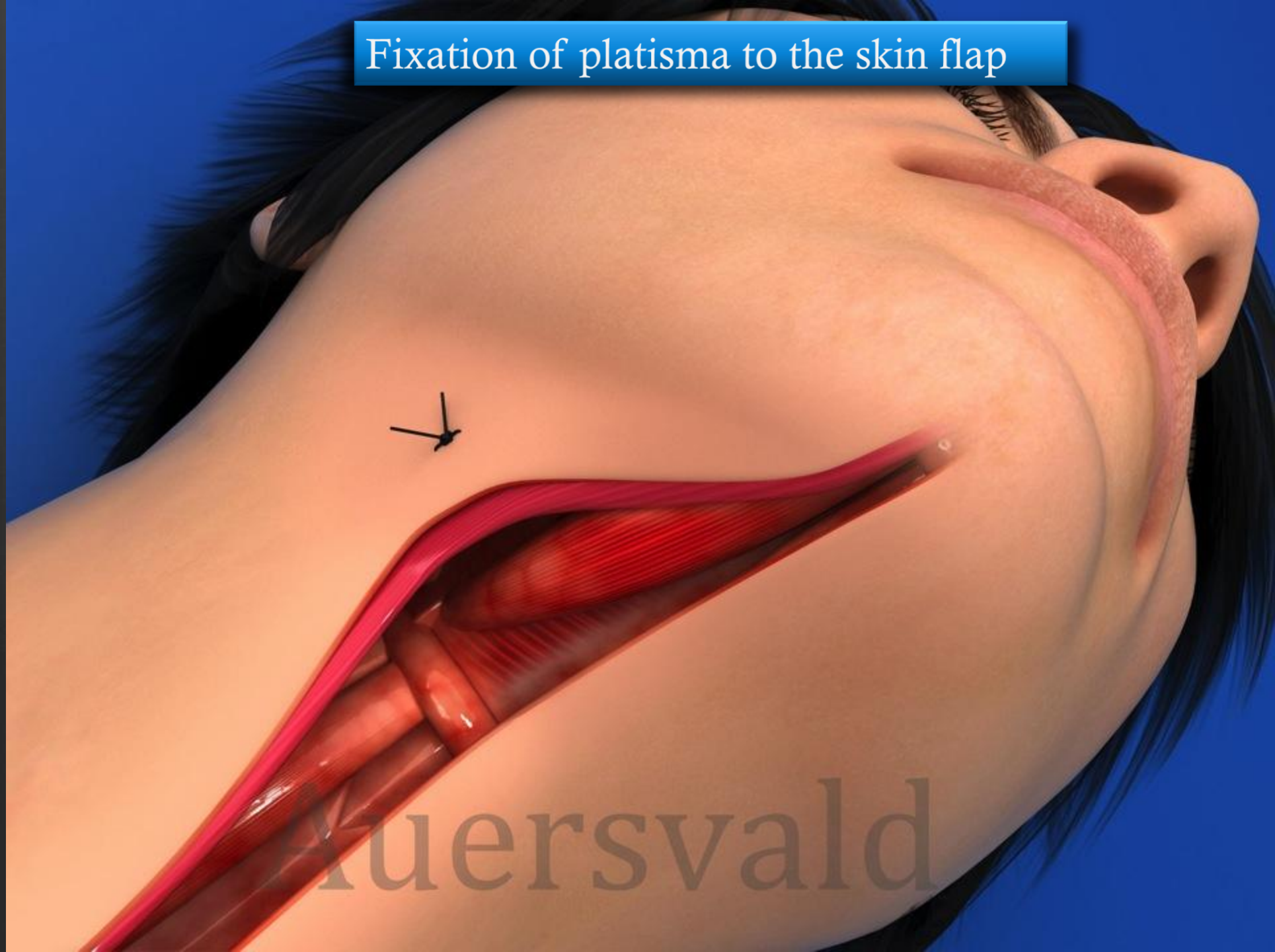

Sub mandibular gland resection

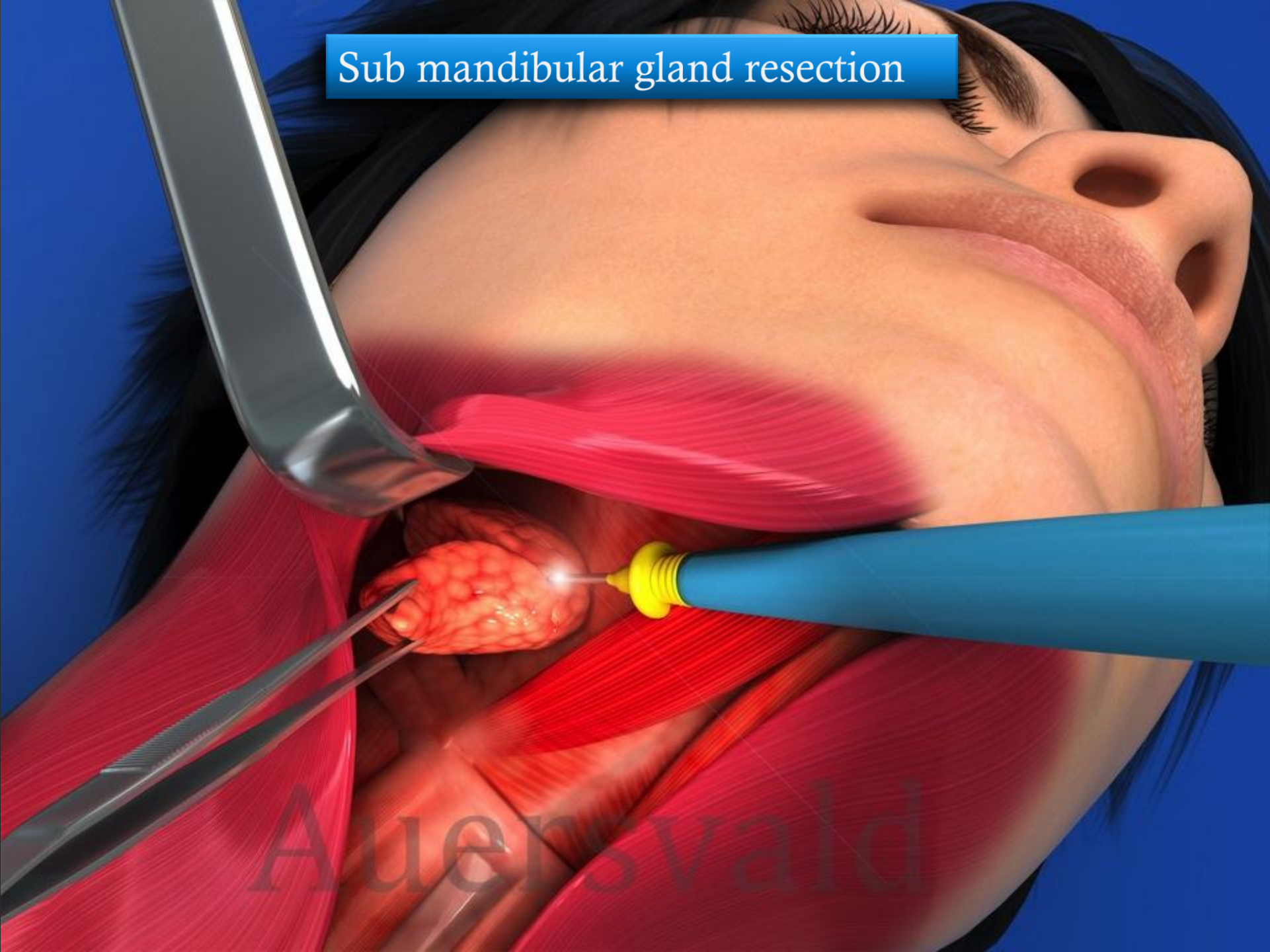

Auersvald

Sub mandibular gland resection



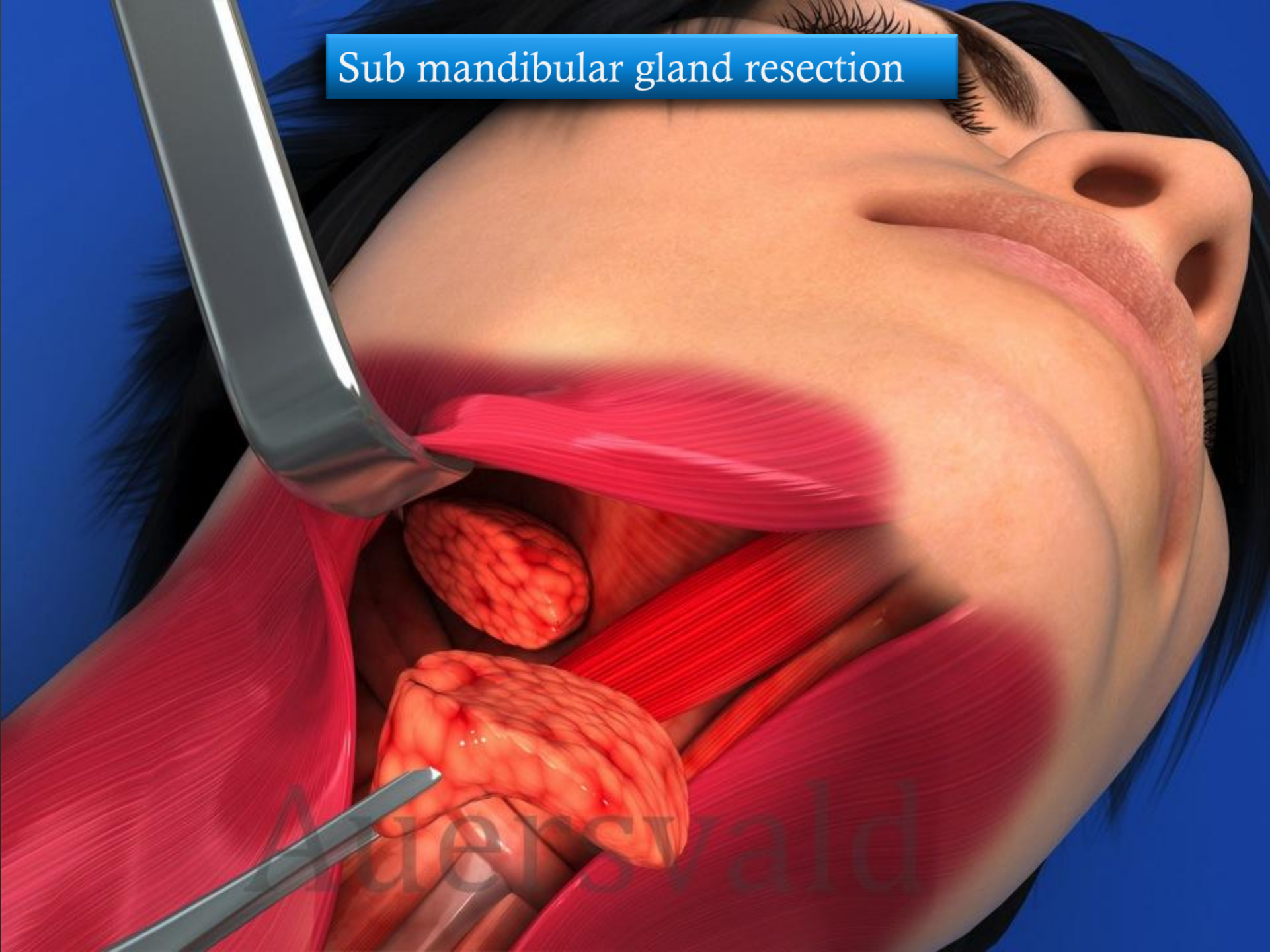

Stitch through the gland



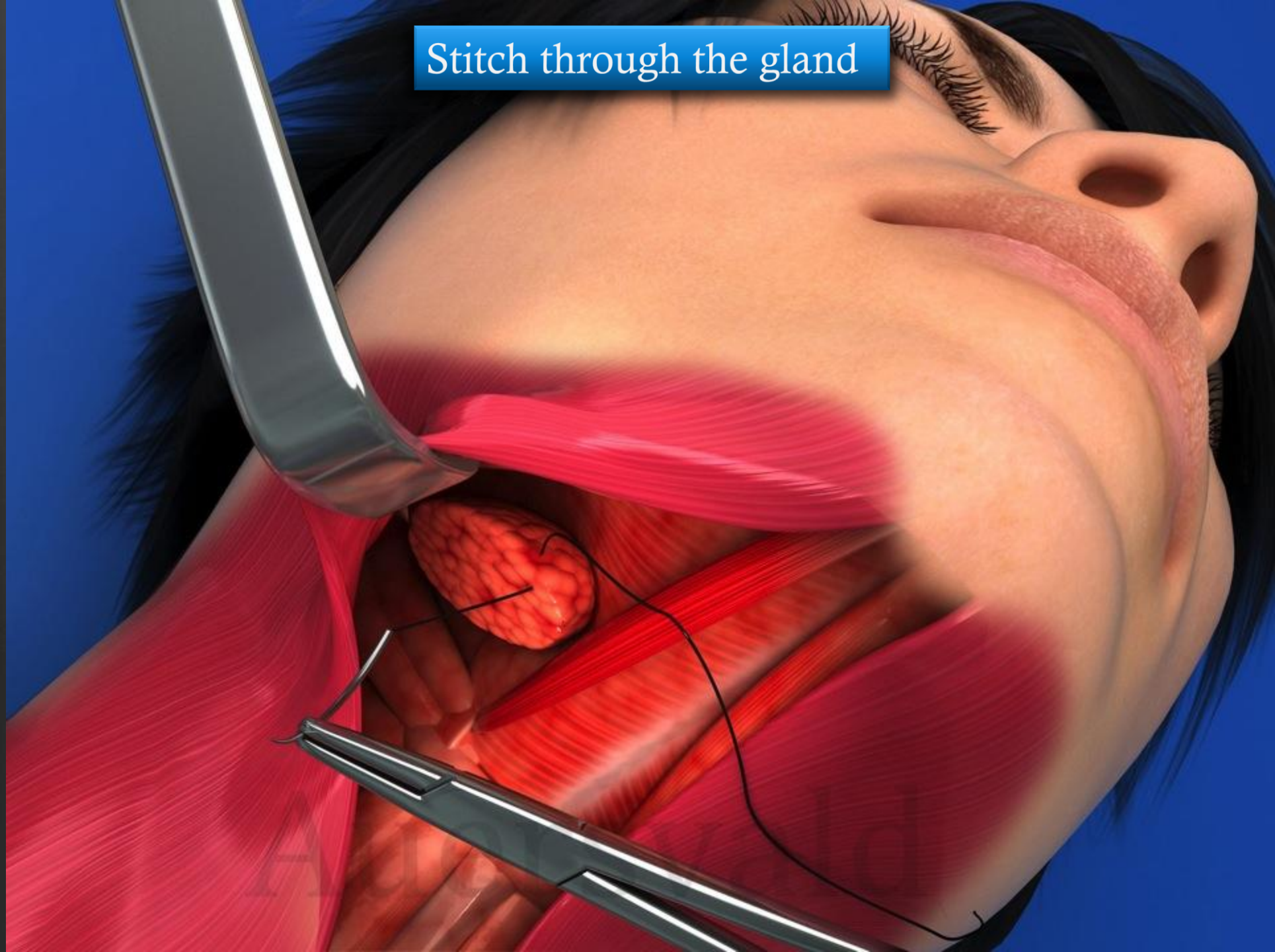

Through the platysma



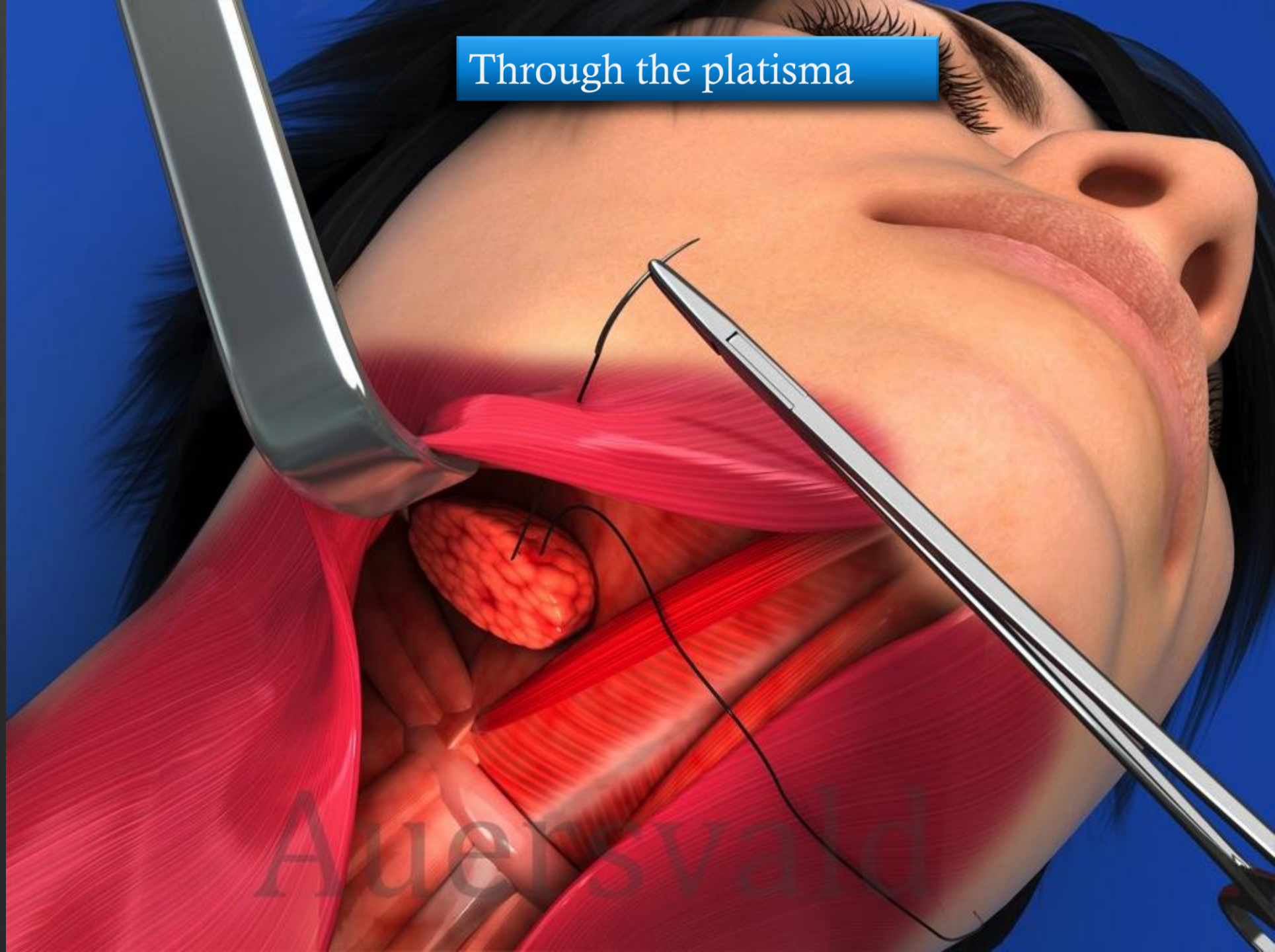

Back through the platysma and through the gland

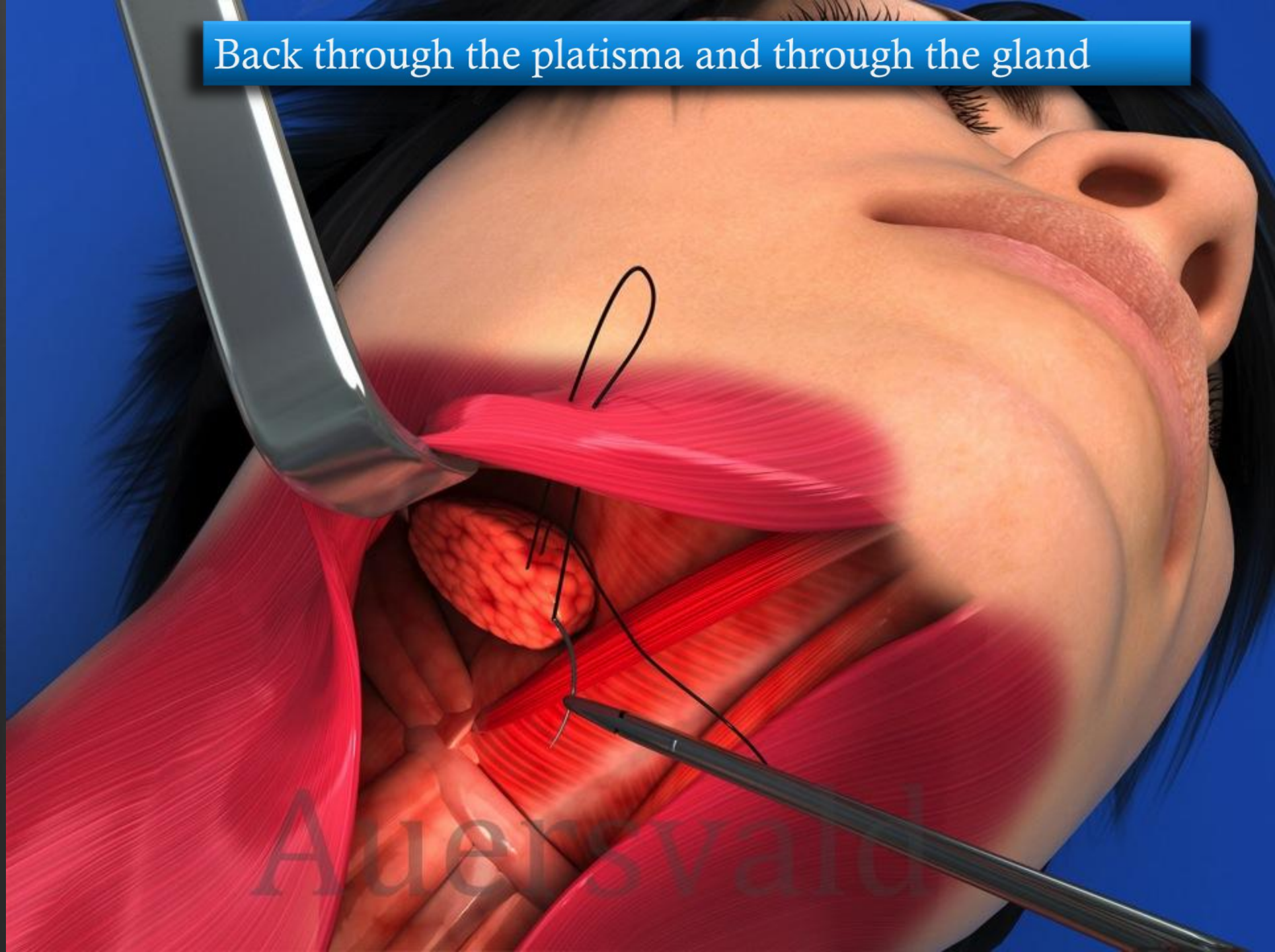

Through the Mylohyoid



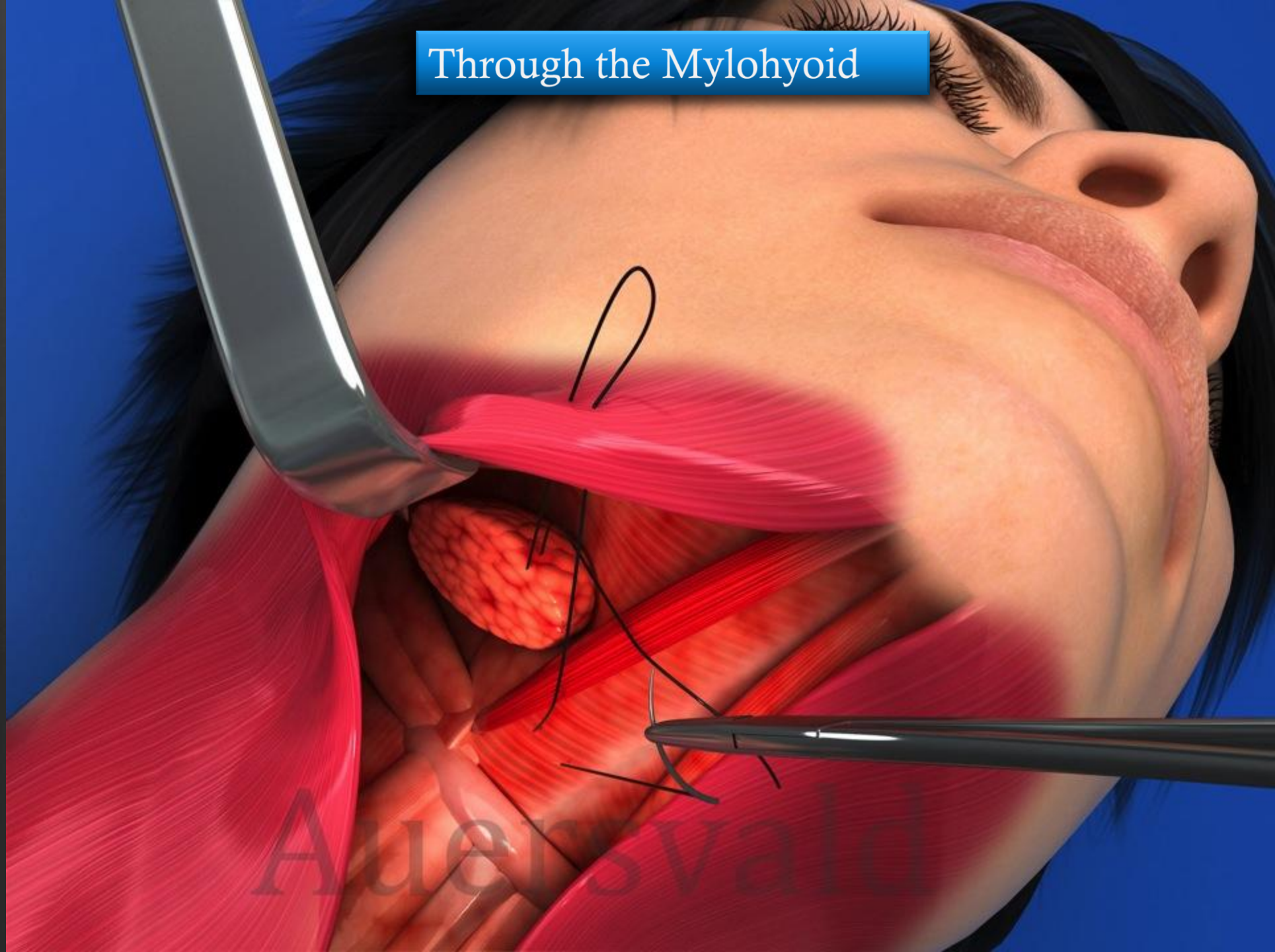

Auerwald

Capsule obliteration



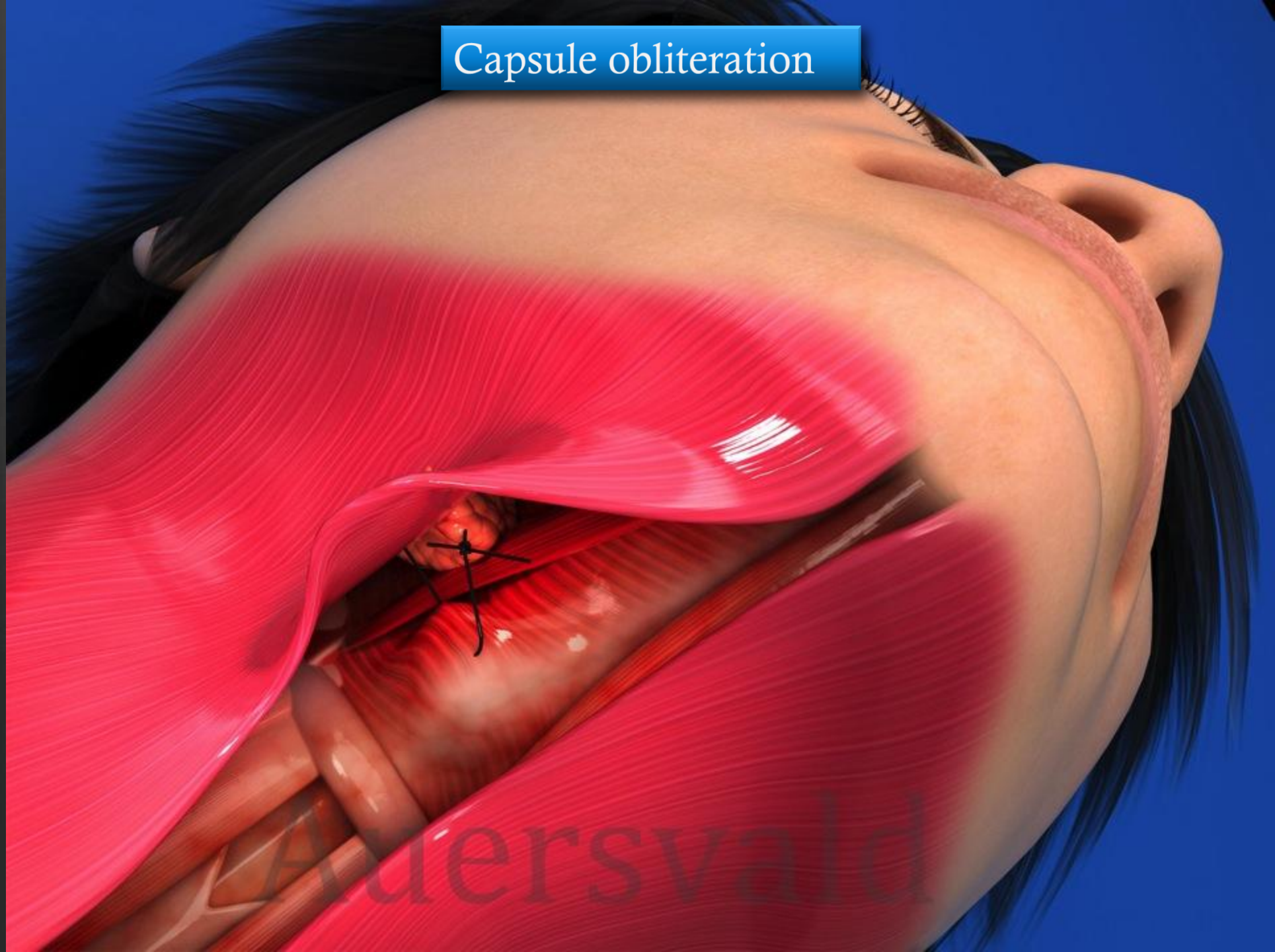

Digastric partial resection

